

FIG. 1A

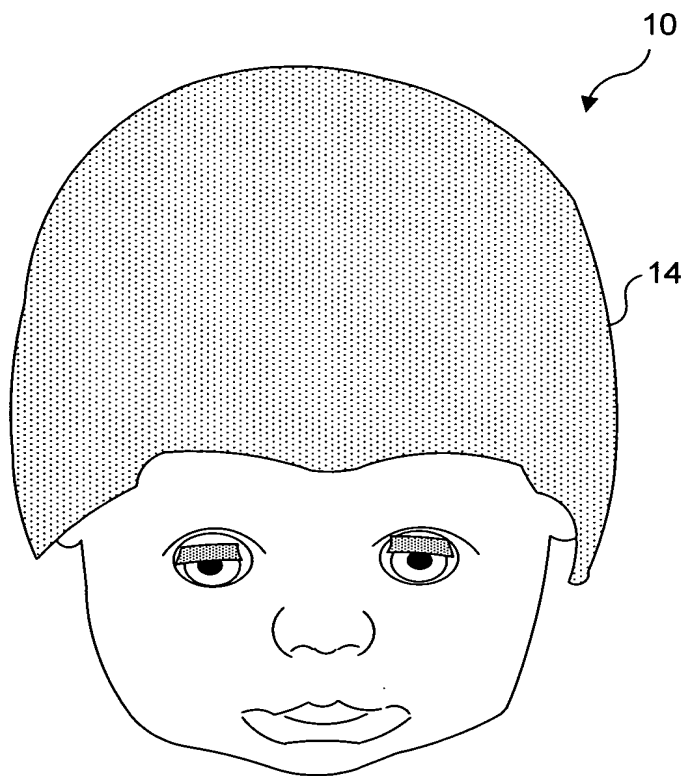

FIG. 1B

FIG. 2A

NORMAL END-TO-END
APPEARANCE OF THE
SAGITTAL AND METOPIC
SUTURES

FIG. 2B

NORMAL BEVELED
APPEARANCE OF CORONAL
AND LAMBDOID SUTURES
ARROWS=ECHOGENIC BONE

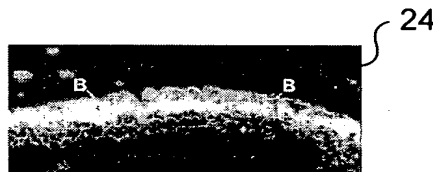

FIG. 2C

FUSED SUTURE:
B=BONE

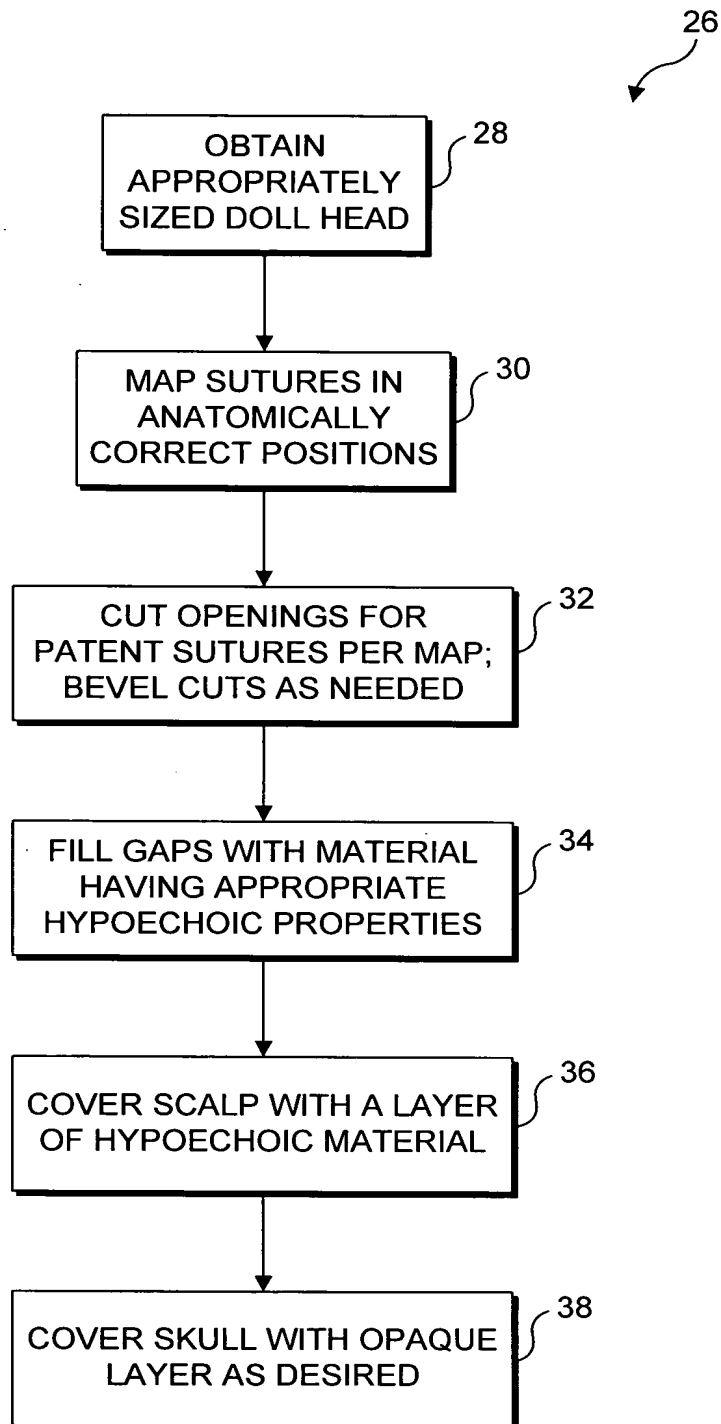

FIG. 3

FIG. 4A



FIG. 5A

FIG. 4B



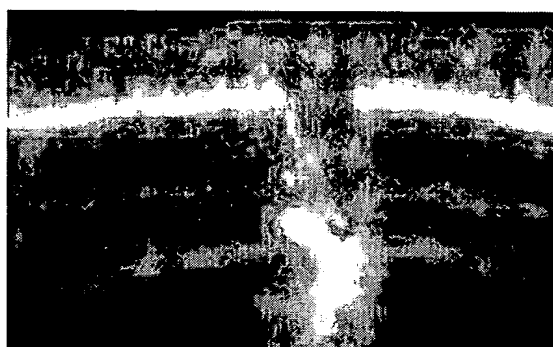

FIG. 5B



FIG. 4C

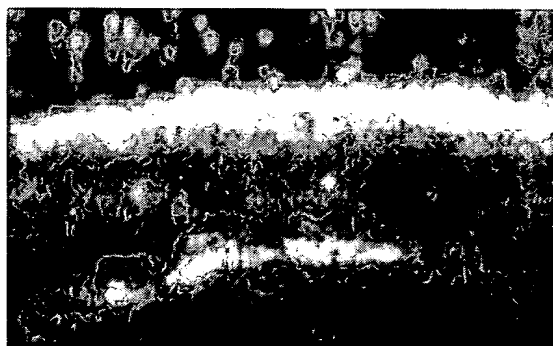

FIG. 5C

FIG. 6



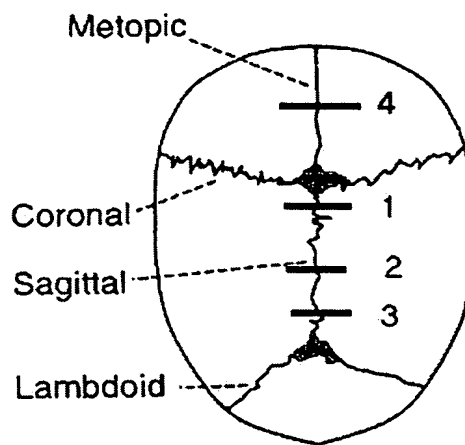

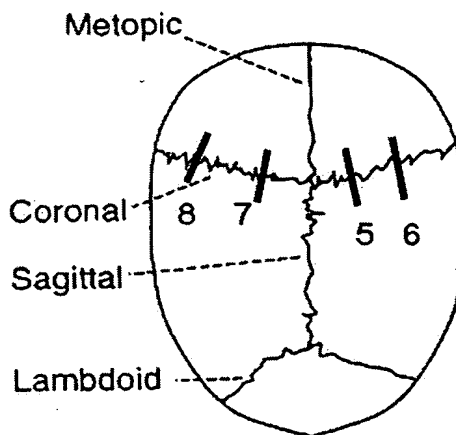

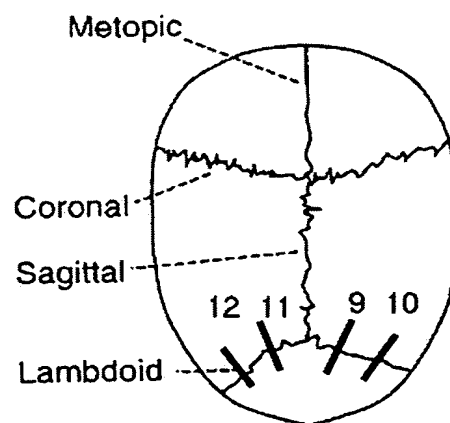

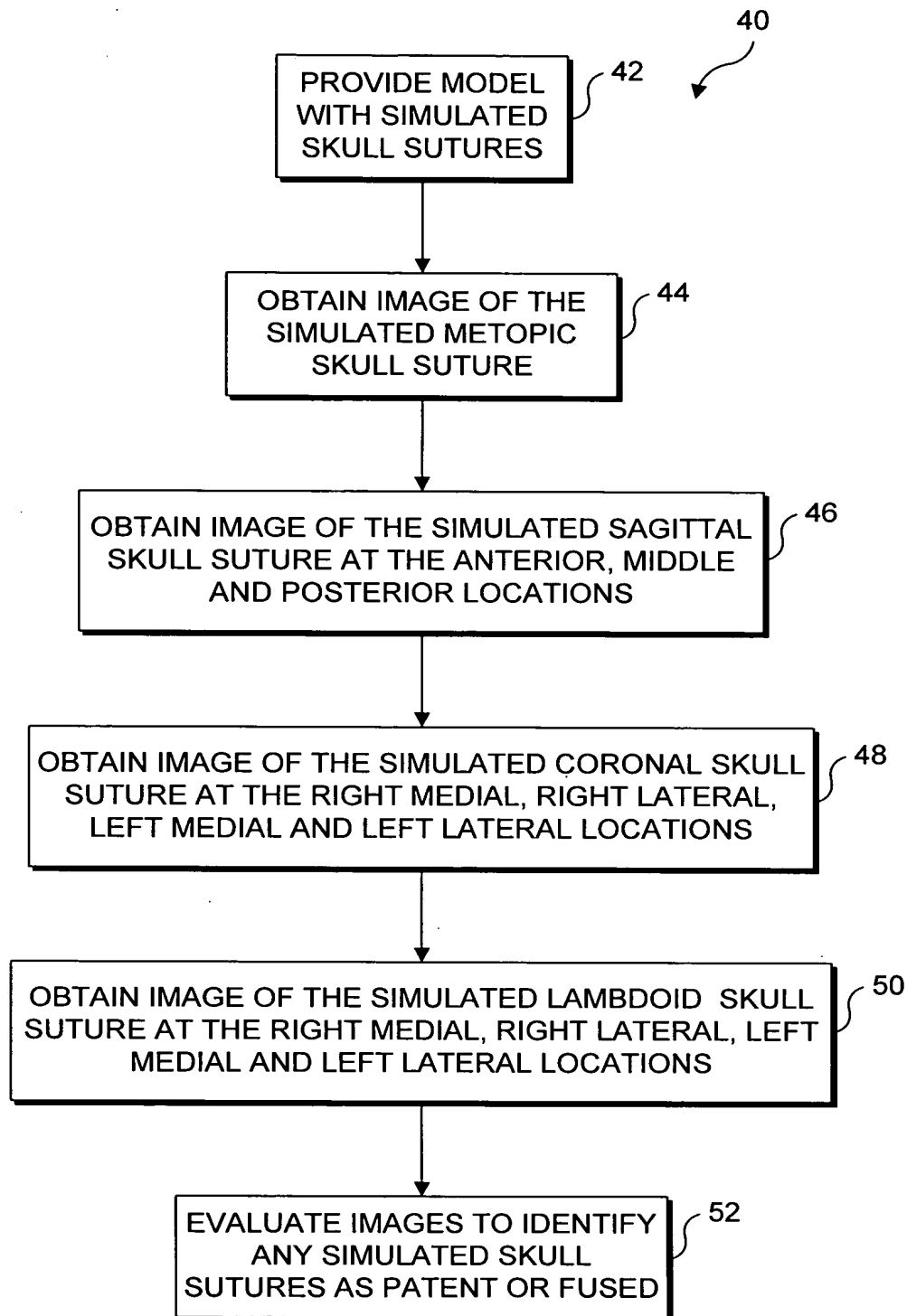

FIG. 7